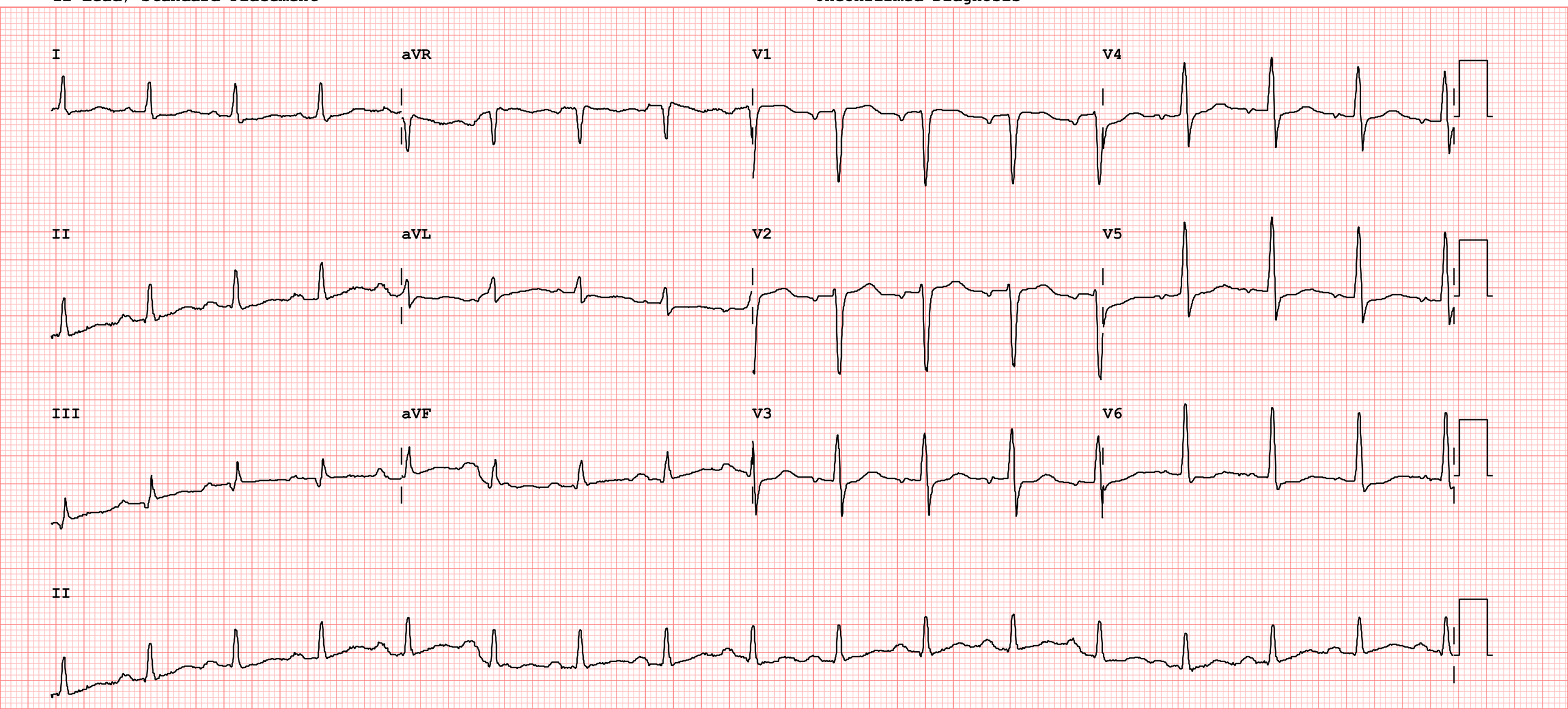
BUDDE SAMBAIAH 18/05/2024 14:51:46

72 Years Male SRINIVASA HEART CENTRE,HNK,WGL.

Rate	97	. SINUS RHYTHM	normal P axis, V-rate 50- 99
RR	619	. PROBABLE LEFT ATRIAL ENLARGEMENT	P >50mS, <-0.10mV V1
PR	191	. BORDERLINE T WAVE ABNORMALITIES	T/QRS ratio < 1/20 or flat T
QRSD	107	. BORDERLINE PROLONGED QT INTERVAL	QTc >475mS
QT	388	. BASELINE WANDER IN LEAD(S) II,III,aVF	
QTcB	493		
QTcF	455		
--AXIS--			
P	77		
QRS	40		
T	46		

- ABNORMAL ECG -

12 Lead; Standard Placement Unconfirmed Diagnosis



Device: Speed: 25 mm/sec Limb: 10 mm/mV Chest: 10.0 mm/mV F 60~ 0.15-150 Hz 100B CL P?